...going one step further



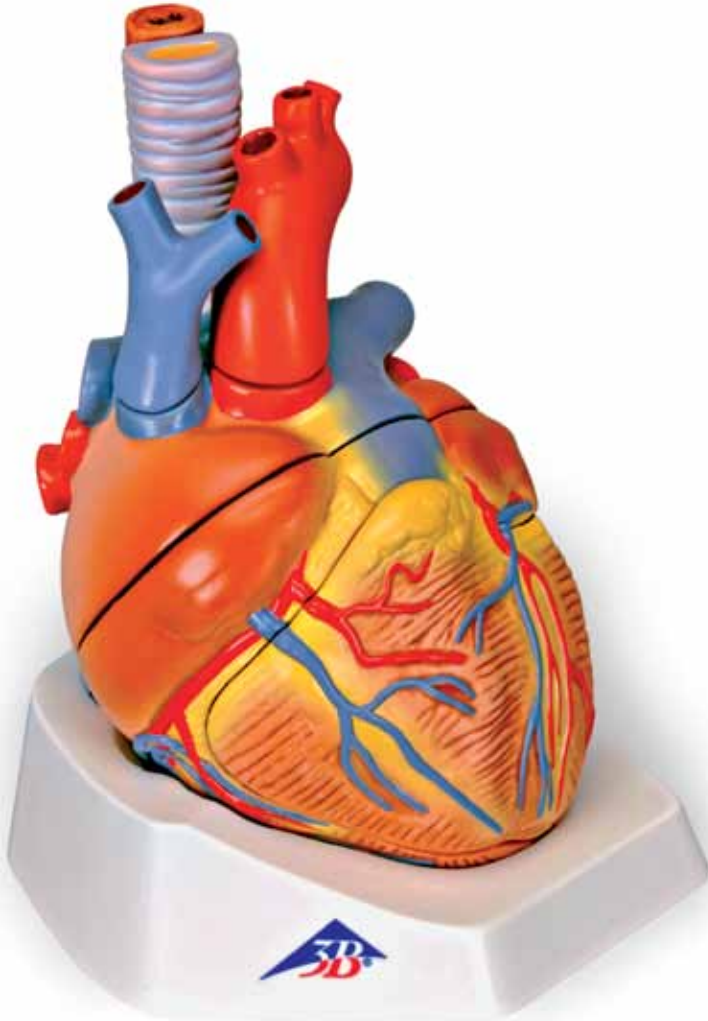

VD253

(1008548)

- 1 Atrium sinistrum
- 2 Ventriculus sinister
- 3 Atrium dextrum
- 4 Ventriculus dexter
- 5 Auricula sinistra
- 6 Auricula dextra
- 7 Valva atrioventricularis sinistra (Valva mitralis)
- 8 Valva atrioventricularis dextra (Valva tricuspidalis)
- 9 Venae pulmonales dextrae
- 10 Valva trunci pulmonalis
- 11 Musculi papillares
- 12 Apex cordis
- 13 Vena cava superior
- 14 Vena cava inferior
- 15 Aorta ascendens
- 16 Arcus aortae
- 17 Truncus pulmonalis
- 18 Venae pulmonales sinistrae
- 19 Arteria coronaria sinistra
- 20 Arteria coronaria dextra
- 21 Sinus coronarius
- 22 Vena cardiaca media
- 23 Truncus brachiocephalicus
- 24 Arteria carotis communis sinistra
- 25 Arteria subclavia sinistra
- 26 Vena brachiocephalica sinistra
- 27 Vena brachiocephalica dextra
- 28 Trachea
- 29 Oesophagus
- 30 Arteria pulmonalis sinistra
- 31 Arteria pulmonalis dextra



Heart

English

- 1 Left atrium
- 2 Left ventricle
- 3 Right atrium
- 4 Right ventricle
- 5 Left auricle
- 6 Right auricle
- 7 Mitral valve
- 8 Tricuspid valve
- 9 Right pulmonary veins
- 10 Pulmonary valve
- 11 Papillary muscle
- 12 Apex of heart
- 13 Superior vena cava
- 14 Inferior vena cava
- 15 Aorta
- 16 Arch of aorta
- 17 Pulmonary trunk
- 18 Left pulmonary veins
- 19 Left coronary artery
- 20 Right coronary artery
- 21 Coronary sinus
- 22 Middle cardiac vein
- 23 Brachiocephalic trunk
- 24 Left common carotid artery
- 25 Left subclavian artery
- 26 Left brachiocephalic vein
- 27 Right brachiocephalic vein
- 28 Trachea
- 29 Oesophagus
- 30 Left pulmonary artery
- 31 Right pulmonary artery



